



HAL
open science

Clinical, Radiologic, and Immunologic Features of Patients With CTLA4 Deficiency With Neurologic Involvement

Cyrille Coustal, Radjiv Goulabchand, Pierre Labauge, Philippe Guilpain, Clarisse Carra-Dallière, Edouard Januel, Eric Jeziorski, Valery Salle, Jean-François Viillard, David Boutboul, et al.

► **To cite this version:**

Cyrille Coustal, Radjiv Goulabchand, Pierre Labauge, Philippe Guilpain, Clarisse Carra-Dallière, et al.. Clinical, Radiologic, and Immunologic Features of Patients With CTLA4 Deficiency With Neurologic Involvement. *Neurology*, 2023, pp.10.1212/WNL.000000000207609. 10.1212/WNL.000000000207609 . hal-04172594

HAL Id: hal-04172594

<https://u-picardie.hal.science/hal-04172594v1>

Submitted on 17 Jan 2025

HAL is a multi-disciplinary open access archive for the deposit and dissemination of scientific research documents, whether they are published or not. The documents may come from teaching and research institutions in France or abroad, or from public or private research centers.

L'archive ouverte pluridisciplinaire **HAL**, est destinée au dépôt et à la diffusion de documents scientifiques de niveau recherche, publiés ou non, émanant des établissements d'enseignement et de recherche français ou étrangers, des laboratoires publics ou privés.

Clinical, Radiologic, and Immunologic Features of Patients With CTLA4 Deficiency With Neurologic Involvement

Cyrille Coustal, MD,* Radjiv Goulabchand, MD, PhD,* Pierre Labauge, PhD, Philippe Guilpain, MD, PhD, Clarisse Carra-Dallière, MD, Edouard Januel, MD, Eric Jeziorski, MD, PhD, Valery Salle, MD, Jean-François Viillard, MD, PhD, David Boutboul, MD, Claire Fieschi, MD, PhD, Delphine Gobert, MD, Nathalie Aladjidi, MD, Patricia Rullier, MD, Julie Graveleau, MD, Marie Piel-Julian, MD, Felipe Suarez, MD, PhD, Benedicte Neven, MD, PhD, Nizar Mahlaoui, MD, and Xavier Ayrignac, MD, PhD*

Correspondence
Dr. Ayrignac
x-ayrignac@chu-montpellier.fr

Neurology® 2023;101:e1560-e1566. doi:10.1212/WNL.0000000000207609

Abstract

Objectives

CTLA4 deficiency (CTLA4d) is a disease with multisystem autoimmune features, including neurologic manifestations. We aimed to describe neurologic involvement in these patients.

Methods

We performed a cross-sectional observational study using the French Reference Centre for Primary Immunodeficiencies (CEREDIH) registry plus a surveillance in national society networks. Participants with confirmed CTLA4d and neurologic involvement were included. Clinical, laboratory, and radiologic features were collected, as well as treatments. Available MRI was double-reviewed.

Results

Among 70 patients with CTLA4d, 13 patients (21%) had neurologic involvement. Neurologic symptoms began at a median age of 18 [15–45] years, mostly occurring after systemic manifestations (median delay: 8.5 [4.5–10.5] years). Main symptoms included headaches, focal deficit (54% each), and seizures (38%). MRI detected at least 1 large contrast-enhancing lesion in 8 patients. Lesions reminiscent of multiple sclerosis lesions were found in 6 patients. Cerebellar (6 patients) and large spinal cord lesions (3 patients) were common. Ten patients were treated with abatacept, of whom 9 (90%) showed good clinical and radiologic response.

Discussion

Neurologic involvement is common among patients with CTLA4d. Despite its rarity, and considering the suspected efficacy of abatacept, neurologists should be aware of the characteristics of CTLA4d neurologic involvement.

*These authors contributed equally to this work.

From the Department of Internal Medicine and Multi-Organic Diseases (C.C., P.G., P.R.), Local Referral Center for Rare Autoimmune Diseases, Montpellier University Hospital; University of Montpellier (C.C., R.G., P.L., P.G., E. Jeziorski, X.A.); Internal Medicine Department (R.G.), CHU Nîmes; Department of Neurology (P.L., C.C.-D., X.A.), Montpellier University Hospital; INM (P.L., X.A.), INSERM; Institute of Regenerative Medicine and Biotherapy (P.G.), INSERM U1183, Montpellier; Sorbonne Université (E. Januel); Institut Pierre Louis d'Epidémiologie et de Santé Publique (E. Januel), Département de Santé Publique; Département de Neurologie (E. Januel), Hôpital Pitié Salpêtrière, AP-HP, Paris; Pediatrics Department (E. Jeziorski), Montpellier University Hospital; Department of Internal Medicine (V.S.), Amiens University Medical Center; Internal Medicine Department (J.-F.V.), Bordeaux University Hospital Centre, Hôpital Haut-Lévêque, Pessac; Clinical Immunology Department (D.B., C.F.), National Reference Center for Castleman Disease; UMR 1149 CRI INSERM (D.B.), Hôpital Saint Louis, Assistance Publique Hôpitaux de Paris (APHP); Université Paris Diderot (D.B., C.F.); Inserm U1126 (C.F.), Centre Hayem, Hôpital Saint-Louis; Internal Medicine Department (D.G.), Hôpital Saint Antoine, APHP, Paris; Pediatric Oncology Hematology Unit (N.A.), Bordeaux University Hospital; Plurithématique CIC (CICP) (N.A.), Centre d'Investigation Clinique (CIC) 1401, INSERM; Centre de Référence National des Cytopénies Autoimmunes de l'Enfant (CEREVANCE) (N.A.), Bordeaux; Department of Internal Medicine (J.G.), Saint-Nazaire Hospital; Department of Internal Medicine (M.P.-J.), Purpan University Hospital, Toulouse; Department of Hematology (F.S.), Necker-Enfants Malades University Hospital, AP-HP; INSERM UMR 1163 and CNRS ERL 8254 (F.S.), Imagine Institut; Descartes University (F.S., B.N.); Pediatric Hematology-Immunology and Rheumatology Department (B.N., N.M.), Hôpital Necker-Enfants Malades, AP-HP; Laboratory of Immunogenetics of Pediatric Autoimmunity (B.N.), INSERM UMR 1163, Imagine Institute; and French National Reference Center for Primary Immune Deficiencies (CEREDIH) (N.M.), Necker Enfants Malades University Hospital, Assistance Publique-Hôpitaux de Paris (AP-HP), Paris, France.

Go to [Neurology.org/N](https://www.neurology.org/N) for full disclosures. Funding information and disclosures deemed relevant by the authors, if any, are provided at the end of the article.

Introduction

CTLA4 expression defect (CTLA4d) is caused by *CTLA4* or *LRBA* sequence variations. These Primary Immune Regulatory Disorders are characterized by autoimmune manifestations, chronic lymphoproliferation, and immunodeficiency. The most frequent manifestations are autoimmune cytopenia (mainly thrombopenia and hemolytic anemia), gastrointestinal disorders (chronic diarrhea and inflammatory bowel disease), skin involvement (e.g., psoriasis), lymphoproliferation, or unusual and recurrent infections.¹ The clinical phenotype is variable, including asymptomatic carriers for CTLA4 sequence variation.¹⁻⁴ Neurologic involvement is reported in 11%–32% of patients.^{5,6} However, a comprehensive description of these patients with neurologic involvement is lacking, as well as the chronological interplay with the other manifestations. Moreover, little is known about the therapeutic effect of CTLA4-Ig fusion protein (abatacept).⁷⁻⁹

We therefore conducted a national study to better characterize neurologic aspects and clinical course of this disease.

Methods

We identified all patients diagnosed with CTLA4d in the French Reference Centre for Primary Immunodeficiencies (CEREDIH) registry from 2005 to February 2021.¹⁰ Genetic screening was without charge for patients with suspicious symptoms. In addition, we surveyed neurology and internal medicine national society networks. Participants eligible for inclusion were confirmed CTLA4d patients (by Sanger sequencing), regardless of age, with neurologic involvement, defined as neurologic symptoms with neuroimaging abnormalities, or abnormal CNS imaging alone. Patients with insufficient data were excluded.

Demographic and medical history data, as well as clinical features regarding autoimmune manifestations, lymphoproliferation, unusual infectious manifestations, and neurologic symptoms, were recorded. We also collected all relevant laboratory features (immunoglobulin (Ig) plasma levels, autoantibodies, lymphocyte subpopulations, CSF analysis, and biopsies) and all CNS imaging. All MRI were double-reviewed by 2 experts in neuroimaging (X.A. and C.C.D.), and longitudinal MRI follow-up was reviewed for each patient when available. We recorded treatment modalities.

Statistical Analyses

Descriptive data were presented with medians and interquartile range. All statistical analyses were performed with Prism 8.0.2 (GraphPad Software, San Diego, CA).

Standard Protocol Approvals, Registrations, and Patient Consents

This study received approval from Montpellier University Hospital Institutional Review Board (#202100812). The ethics committee waived participant consent.

Data Availability

Anonymized data not published within this article will be made available by request to the corresponding author.

Results

Seventy patients were identified with CTLA4d, of whom 13 (21%) had neurologic involvement (eFigure 1, links.lww.com/WNL/C995).

Clinical Features and Chronologic Interplay

Table 1 presents all clinical features and age of onset. eTable 1 (links.lww.com/WNL/C997) presents the detailed characteristics of each individual. eAppendix 1 (links.lww.com/WNL/C998) describes 2 clinical vignettes.

Eleven patients presented neurologic symptoms at a median age of 18 [15–45] years. They included treatment-resistant headaches (7 patients, 54%), focal deficit (7 patients, 54%), seizures (5 patients, 38%), and early cognitive decline (patient #3). Five patients displayed a visual impairment related to CNS lesions (n = 3) or optic nerve involvement (n = 2). Four patients had myelitis.

The overall median follow-up was 13.6 [9.6–19.7] years. Figure 1 shows each individual disease course. Most patients (69%) were symptomatic before the age 20 years, but 3 patients (23%) exhibited symptoms after the age 35 years. Autoimmune and infectious manifestations were the first symptoms of the disease in 12/13 patients (92%), with neurologic symptoms occurring after a median time of 8.5 [4.5–10.5] years.

MRI Characteristics

Eight patients (62%) presented ≥ 1 large contrast-enhancing lesion, located within the supratentorial white matter or cortical and juxtacortical (n = 7 each, 88%) (Figure 2, A1–B4, eFigure 2, links.lww.com/WNL/C996). Cerebellar lesions were identified in 6 patients (75%) (Figure 2, B1–B4). Three patients had ≥ 1 pseudotumoral (>3 cm) lesion. Leptomeningeal involvement with gadolinium enhancement was observed in patients with cortical lesions and cerebellar lesions (3/7 and 6/6, respectively) (Figure 2, D1–D4). Nine patients had small punctate lesions (Figure 2, C1–C4), reminiscent of multiple sclerosis (MS) for 6 patients (Dawson fingers lesions and ovoid lesions perpendicular to the lateral ventricles) (Figure 2, C3–C4).

Three patients had transverse myelitis (large, contrast-enhancing lesions involving ≥ 3 spinal cord levels) (Figure 2, E and F).

Biological Features

Laboratory tests (Table 1) mainly showed lymphopenia (77%), hypogammaglobulinemia (69%), and low switched memory B cells with increased naïve B cells.

Table 1 Patient Characteristics

Characteristic	n = 13
Sex, M/F	5/8
Sequence variation, CTLA4/LRBA	12/1
Age of first autoimmune manifestations—y, median [IQR]	6 [3–15]
Age of first infectious manifestations—y, median [IQR]	14 [4–24]
Age of first neurologic symptoms—y, median [IQR]	18 [15–45]
Autoimmunity, n (%)	
Enteropathy	11 (85)
ITP/AIHA/AIN	9 (69)/6 (46)/3 (23)
Cutaneous ^a	8 (62)
Others ^b	5 (38)
Uveitis	3 (23)
Lymphoproliferation, n (%)	
LNE/SM/HM	10 (77)/12 (92)/7 (54)
Other organs	10 (77)
Infectious manifestations, n (%)	
11 (85)	
Neurologic symptoms, n (%)	
Headaches	7 (54)
Focal deficits	7 (54)
Seizure	5 (38)
Visual field defect	5 (38)
Spinal cord symptoms	3 (23)
Optic neuritis	2 (15)
Cognitive decline	1 (8)
Cancer, n (%)	2 (15) ^a
Granulomatosis, n (%)	7 (54)
Whole blood count features	
Lymphocytes, G/L—median [IQR]	1,113 [750–1,669]
Lymphocytes <1 G/L, n (%)	6 (46)
Eosinophilia, n (%)	2 (15)
Monocytopenia, n (%)	1 (8)
Hypogammaglobulinemia, n (%)	
9 (69)	
Decreased Ig subtypes, n (%)	
IgG1	3/6 (50)
IgG2	6/6 (100)
IgG3	0/6 (0)
IgG4	4/6 (67)
IgA	11/11 (100)
IgM	6/11 (55)

Table 1 Patient Characteristics (*continued*)

Characteristic	n = 13
Autoantibodies, n (%)	
Positive Coombs	6/8 (75)
Organ-specific antibodies	3 (23)
Antinuclear antibodies	1 (8)
CSF analysis	
White blood cells elevation, n (%)	8/9 (89)
White blood cells—/μL, median [IQR]	23 [11–96]
Proteins—mg/dL, median [IQR]	56 [37–106]
Oligoclonal bands, n (%)	5/6 (83)
MRI features, n (%)	
Small punctate lesions	9 (69)
Large contrast-enhancing lesion	8 (62)
Spinal cord involvement	4 (30)

Abbreviation: IQR = interquartile range.
^a Psoriasis, eczema, or vitiligo.
^b Two type 1 diabetes, 2 ovaritis, 1 myocarditis, 1 nephritis, and 1 chronic sialadenitis.

Nine patients underwent CSF analysis, commonly showing elevated white blood cell counts (8/9 patients, 89%), increased protein level (6/8 patients, 75%), and oligoclonal bands (OCBs, 5/6, 83%).

Three patients had brain biopsy, all showing polyclonal lymphoproliferative features, in addition to granuloma and vasculitis-like aspects in 1 patient.

Treatment Strategies and Outcome

Most patients received glucocorticoids (GC) (eTable 1, links. www.com/WNL/C997), at 1–2 mg/kg/d of prednisone equivalent, with an overall good clinical and radiologic response. Seven (54%) patients needed immunosuppressants (eTable 1).

Ten patients received abatacept for neurologic indication or a concomitant systemic manifestation, with a dosing of 500–1500 mg monthly, after a median time of 8.6 [6–13.2] years from neurologic symptoms onset. CNS imaging was available for 9 of these patients. With a median follow-up of 4 [3–12] months, only 1 patient experienced a clinicrodiologic relapse (severe myelitis 4 months after treatment onset). None of the others had new lesion or gadolinium enhancement.

Discussion

Our study confirms that approximately 1 in 5 patients with CTLA4d had neurologic involvement, consistent with

Figure 1 Clinical Course of All Patients

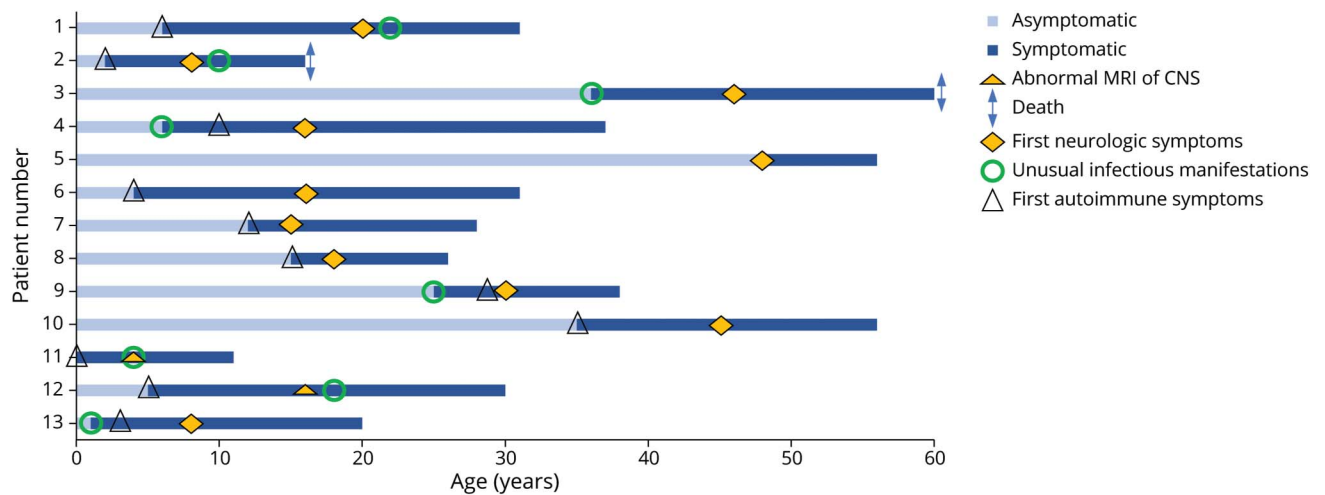

Figure 2 MRI Characteristics of CTLA4d Patients



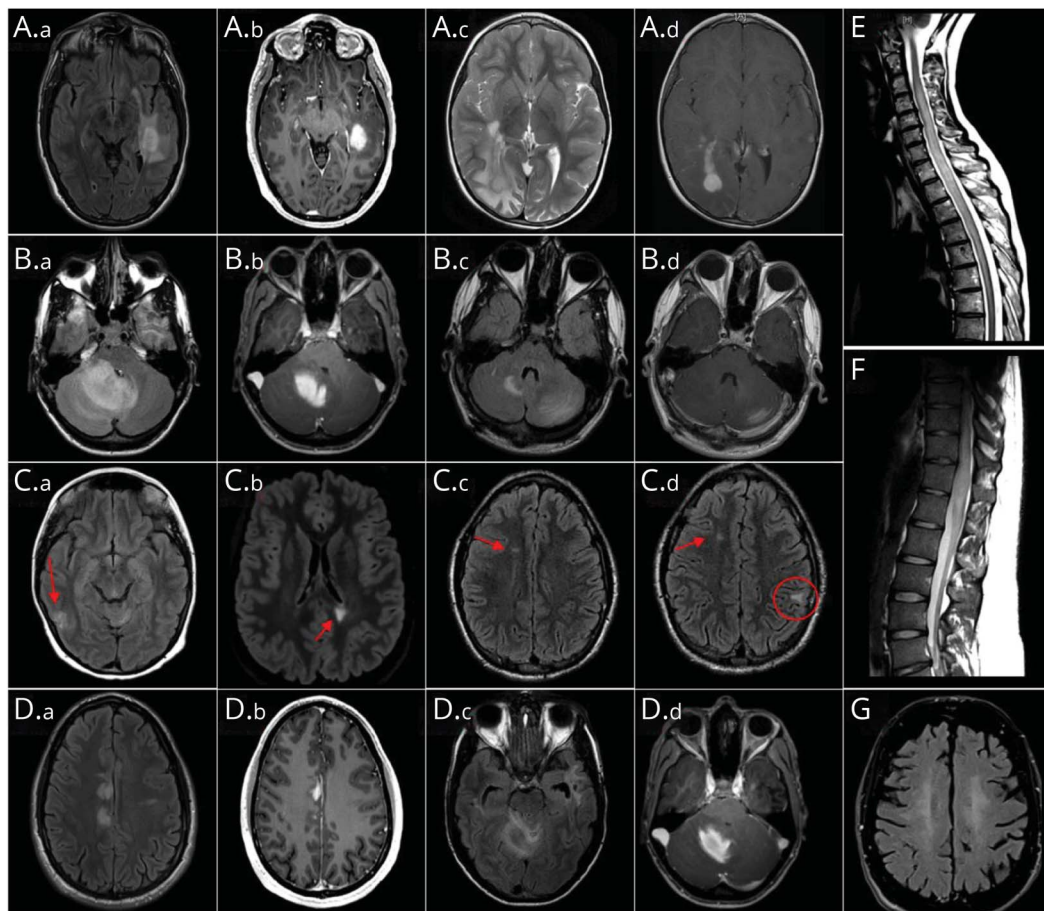

(A) Large supratentorial lesions (A.a: axial FLAIR; A.b: axial T1 with gadolinium; A.c: axial T2; A.d: axial T1 with gadolinium); (B) large infratentorial lesions (B.a: axial FLAIR; B.b: axial T1 with gadolinium; B.c: axial FLAIR; B.d: axial T1 with gadolinium); (C) small lesions (C.a: small leptomeningeal lesions; C.b: small nonspecific lesion; C.c-C.d: small MS-like lesions); (D) gadolinium enhancement (D.a-D.b: in supratentorial lesions; D.c-D.d: in infratentorial lesions); (E, F) large spinal cord lesions (gadolinium enhancement not shown); (G) diffuse leukoencephalopathy.

previous studies.^{5,6,11} We confirm that headaches and seizures are the 2 leading symptoms,⁶ but we also report more unusual presentations such as optic neuritis and early cognitive decline.

Although most patients were symptomatic before the age 20 years, 3 patients exhibited late-onset disease, suggesting that CTLA4d should also be considered in adults. Although 92% of patients showed autoimmune and/or unusual infectious manifestations before, neurologic manifestations can happen long after diagnosis. The most frequent neurologic course was characterized by remitting/relapsing focal deficit, but subacute presentation (myelitis and headaches) and slowly progressive presentation (cognitive decline) were also possible. The most characteristic MRI features of CTLAd were large (usually multiple) contrast-enhancing lesions, and the symptoms were disproportionally mild considering the size of the lesions.

Another interesting feature was the relatively high proportion of patients with lesions that could harbor MS-like features. This is particularly important because 1 patient (#5) was eventually diagnosed with MS. However, the identification of similar lesions in other patients from our cohort is intriguing, and it is unclear whether the CTLA4d may have modified the clinical phenotype and disease progression in this patient. These presentations might suggest potential underlying common immunologic mechanisms between CTLA4d and genuine MS.¹² Unfortunately, high resolution susceptibility imaging was not available, precluding assessment of the presence of central vein sign or rim lesions that are considered highly specific for MS.¹³

Regarding therapeutic aspects, literature data suggest that GC are effective both clinically and radiologically.^{6,9,11} However, considering the severe effect of long-term GC treatment, the use of GC-sparing agents (e.g., sirolimus and rituximab) is highly recommended.^{1,5,11}

We reported a good abatacept treatment response on neurologic features in 9/10 (90%) patients, as suggested previously.^{8,9,11} However, because of the concomitant use of GC, more data are needed to assess the specific impact of abatacept on neurologic involvement.

There are limitations in our work, mainly due to retrospective design: MRI acquisitions and follow-up were not standardized. Moreover, because extraneurologic features are often predominant and because of the potential fluctuations in MRI lesions, the exact frequency of neurologic involvement may have been underestimated. Nonetheless, this series is the first to describe detailed chronologic data and the effect of abatacept on the neurologic aspects of CTLA4d.

To conclude, multiple neurologic presentations are not uncommon in CTLA4d, with distinct MRI patterns. Owing to a suspected therapeutic effect of abatacept, early screening and

management is recommended. Larger studies could investigate the benefit of early exposure to abatacept in patients with CTLA4d to prevent/slow down the neurologic damage of the disease.

Acknowledgment

We are grateful to Sarah Kabani for grammar editing of the manuscript.

Study Funding

The authors report no targeted funding.

Disclosure

E. Jeziorski reports reimbursement for conference registration fees, travel expenses, and accommodation from Sanofi Genzyme, outside the submitted work. Go to [Neurology.org/N](https://www.neurology.org/N) for full disclosures.

Publication History

Received by *Neurology* December 23, 2022. Accepted in final form May 18, 2023. Submitted and externally peer reviewed. The handling editor was Deputy Editor Olga Ciccarelli, MD, PhD, FRCP.

Appendix Authors

Name	Location	Contribution
Cyrille Coustal, MD	Department of Internal Medicine and Multiorganic Diseases, Local Referral Center for Rare Autoimmune Diseases, Montpellier University Hospital; University of Montpellier, France	Drafting/revision of the manuscript for content, including medical writing for content; major role in the acquisition of data; study concept or design; analysis or interpretation of data
Radjiv Goulabchand, MD, PhD	University of Montpellier; Internal Medicine Department, CHU Nîmes, France	Drafting/revision of the manuscript for content, including medical writing for content; major role in the acquisition of data; study concept or design; analysis or interpretation of data
Pierre Labauge, PhD	University of Montpellier; Department of Neurology, Montpellier University Hospital; INM, INSERM, Montpellier, France	Drafting/revision of the manuscript for content, including medical writing for content; study concept or design
Philippe Guilpain, MD, PhD	Department of Internal Medicine and Multiorganic Diseases, Local Referral Center for Rare Autoimmune Diseases, Montpellier University Hospital; University of Montpellier; Institute of Regenerative Medicine and Biotherapy, INSERM U1183, Montpellier, France	Drafting/revision of the manuscript for content, including medical writing for content
Clarisse Carra-Dallière, MD	Department of Neurology, Montpellier University Hospital, France	Drafting/revision of the manuscript for content, including medical writing for content; analysis or interpretation of data

Appendix (continued)

Name	Location	Contribution
Edouard Januel, MD	Sorbonne Université; Institut Pierre Louis d'Epidémiologie et de Santé Publique, Département de Santé Publique; Département de Neurologie, Hôpital Pitié Salpêtrière, AP-HP, Paris, France	Drafting/revision of the manuscript for content, including medical writing for content; major role in the acquisition of data
Eric Jeziorski, MD, PhD	University of Montpellier; Pediatrics Department, Montpellier University Hospital, France	Drafting/revision of the manuscript for content, including medical writing for content
Valery Salle, MD	Department of Internal Medicine, Amiens University Medical Center, France	Drafting/revision of the manuscript for content, including medical writing for content; major role in the acquisition of data
Jean-François Viillard, MD, PhD	Internal Medicine Department, Bordeaux University Hospital Centre, Hôpital Haut-Lévêque, Pessac, France	Drafting/revision of the manuscript for content, including medical writing for content
David Boutboul, MD	Clinical Immunology Department, National Reference Center for Castleman Disease; UMR 1149 CRI INSERM, Hôpital Saint-Louis, Assistance Publique-Hôpitaux de Paris (APHP); Université Paris Diderot, France	Drafting/revision of the manuscript for content, including medical writing for content
Claire Fieschi, MD, PhD	Clinical Immunology Department, National Reference Center for Castleman Disease, Hôpital Saint-Louis, Assistance Publique-Hôpitaux de Paris (APHP); Université Paris Diderot; Inserm U1126, Centre Hayem, Hôpital Saint-Louis, Paris, France	Drafting/revision of the manuscript for content, including medical writing for content
Delphine Gobert, MD	Internal Medicine Department, Hôpital Saint Antoine, APHP, Paris, France	Drafting/revision of the manuscript for content, including medical writing for content
Nathalie Aladjidi, MD	Pediatric Oncology Hematology Unit, Bordeaux University Hospital; Plurithématique CIC (CICP), Centre d'Investigation Clinique (CIC) 1401, INSERM; Centre de Référence National des Cytopenies Autoimmunes de l'Enfant (CEREVAN), Bordeaux, France	Drafting/revision of the manuscript for content, including medical writing for content
Patricia Rullier, MD	Department of Internal Medicine and Multiorgan Diseases, Local Referral Center for Rare Autoimmune Diseases, Montpellier University Hospital, France	Drafting/revision of the manuscript for content, including medical writing for content
Julie Graveleau, MD	Department of Internal Medicine, Saint-Nazaire Hospital, France	Drafting/revision of the manuscript for content, including medical writing for content

Appendix (continued)

Name	Location	Contribution
Marie Piel-Julian, MD	Department of Internal Medicine, Purpan University Hospital, Toulouse, France	Drafting/revision of the manuscript for content, including medical writing for content
Felipe Suarez, MD, PhD	Department of Hematology, Necker-Enfants Malades University Hospital, AP-HP; INSERM UMR1163 and CNRS ERL 8254, Imagine Institut; Descartes University, Paris, France	Drafting/revision of the manuscript for content, including medical writing for content
Benedicte Neven, MD, PhD	Descartes University; Pediatric Hematology-Immunology and Rheumatology Department, Hôpital Necker-Enfants Malades, AP-HP; Laboratory of Immunogenetics of Pediatric Autoimmunity, INSERM UMR 1163, Imagine Institute, Paris, France	Drafting/revision of the manuscript for content, including medical writing for content
Nizar Mahlaoui, MD	Pediatric Hematology-Immunology and Rheumatology Department, Hôpital Necker-Enfants Malades, AP-HP; French National Reference Center for Primary Immune Deficiencies (CEREDIH), Necker-Enfants Malades University Hospital, Assistance Publique-Hôpitaux de Paris (AP-HP), Paris, France	Drafting/revision of the manuscript for content, including medical writing for content; major role in the acquisition of data
Xavier Ayrignac, MD, PhD	University of Montpellier; Department of Neurology, Montpellier University Hospital; INM, INSERM, Montpellier, France	Drafting/revision of the manuscript for content, including medical writing for content; major role in the acquisition of data; study concept or design; analysis or interpretation of data

References

- Jamee M, Hosseinzadeh S, Sharifinejad N, et al. Comprehensive comparison between 222 CTLA-4 haploinsufficiency and 212 LRBA deficiency patients: a systematic review. *Clin Exp Immunol*. 2021;205(1):28-43. doi:10.1111/cei.13600
- Schubert D, Bode C, Kenefick R, et al. Autosomal dominant immune dysregulation syndrome in humans with CTLA4 mutations. *Nat Med*. 2014;20(12):1410-1416. doi:10.1038/nm.3746
- Lo B, Zhang K, Lu W, et al. AUTOIMMUNE DISEASE. Patients with LRBA deficiency show CTLA4 loss and immune dysregulation responsive to abatacept therapy. *Science*. 2015;349(6246):436-440. doi:10.1126/science.aaa1663
- Gámez-Díaz L, August D, Stepensky P, et al. The extended phenotype of LPS-responsive beige-like anchor protein (LRBA) deficiency. *J Allergy Clin Immunol*. 2016;137(1):223-230. doi:10.1016/j.jaci.2015.09.025
- Schwab C, Gabrysch A, Olbrich P, et al. Phenotype, penetrance, and treatment of 133 cytotoxic T-lymphocyte antigen 4-insufficient subjects. *J Allergy Clin Immunol*. 2018;142(6):1932-1946. doi:10.1016/j.jaci.2018.02.055
- Schindler MK, Pittaluga S, Enose-Akahata Y, et al. Haploinsufficiency of immune checkpoint receptor CTLA4 induces a distinct neuroinflammatory disorder. *J Clin Invest*. 2020;130(10):5551-5561. doi:10.1172/JCI135947
- Lanz AL, Riester M, Peters P, et al. Abatacept for treatment-refractory pediatric CTLA4-haploinsufficiency. *Clin Immunol*. 2021;229:108779. doi:10.1016/j.clim.2021.108779
- Kiykim A, Ogulur I, Dursun E, et al. Abatacept as a long-term targeted therapy for LRBA deficiency. *J Allergy Clin Immunol Pract*. 2019;7(8):2790-2800.e15. doi:10.1016/j.jaip.2019.06.011
- van Leeuwen EM, Cuadrado E, Gerrits AM, Witteveen E, de Bree GJ. Treatment of intracerebral lesions with abatacept in a CTLA4-haploinsufficient patient. *J Clin Immunol*. 2018;38(4):464-467. doi:10.1007/s10875-018-0511-1

10. Alligon M, Mahlaoui N, Courteille V, et al. An appraisal of the frequency and severity of noninfectious manifestations in primary immunodeficiencies: a study of a national retrospective cohort of 1375 patients over 10 years. *J Allergy Clin Immunol.* 2022; 149(6):2116-2125. doi:10.1016/j.jaci.2021.12.790
11. Egg D, Rump IC, Mitsuiki N, et al. Therapeutic options for CTLA-4 insufficiency. *J Allergy Clin Immunol.* 2022;149(2):736-746. doi:10.1016/j.jaci.2021.04.039
12. Wang H, Wang K, Zhong X, et al. Plasma sCD28, sCTLA-4 levels in neuromyelitis optica and multiple sclerosis during relapse. *J Neuroimmunol.* 2012;243(1-2):52-55. doi:10.1016/j.jneuroim.2011.11.010
13. Maggi P, Absinta M, Grammatico M, et al. Central vein sign differentiates multiple sclerosis from central nervous system inflammatory vasculopathies. *Ann Neurol.* 2018; 83(2):283-294. doi:10.1002/ana.25146